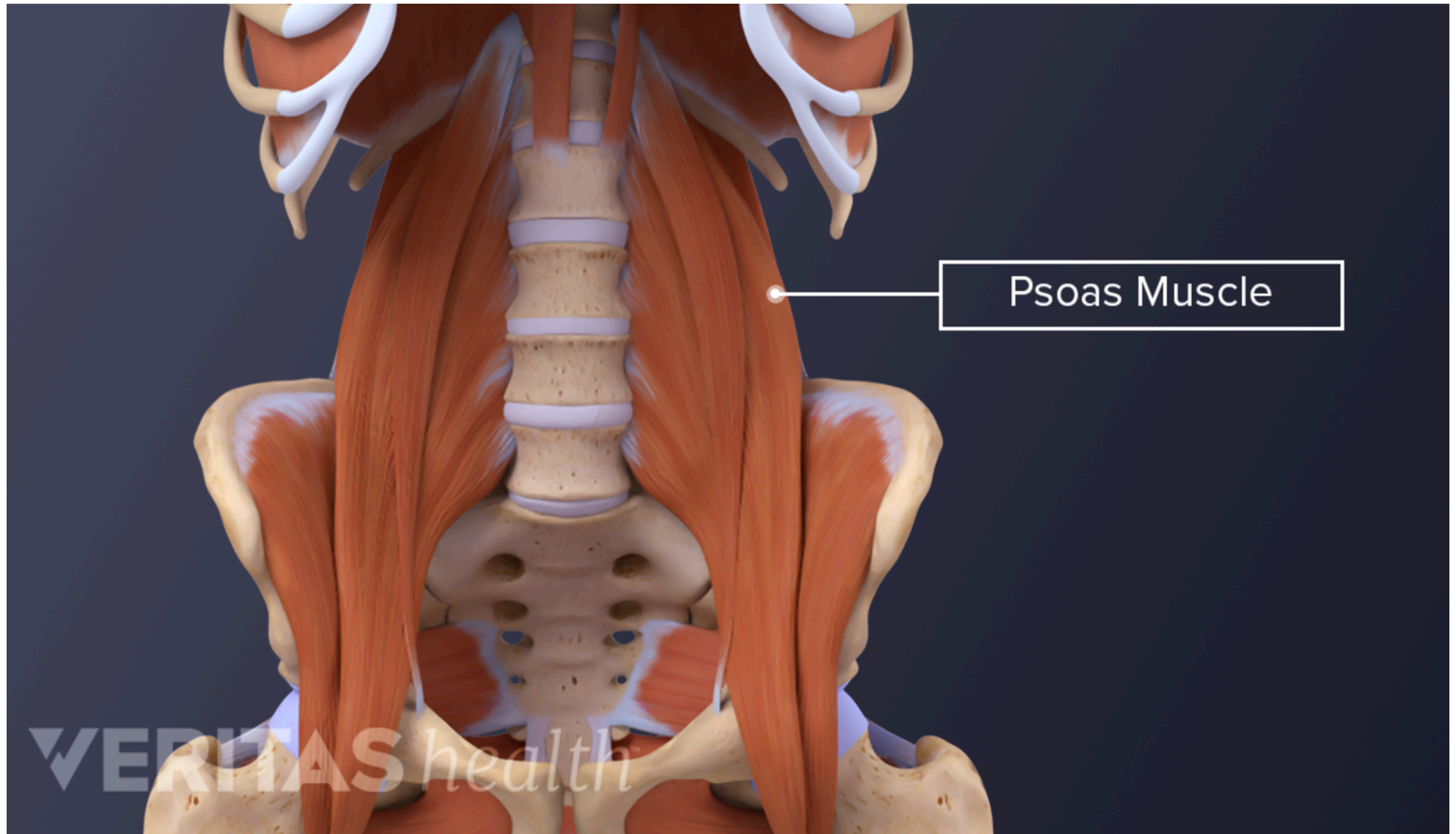
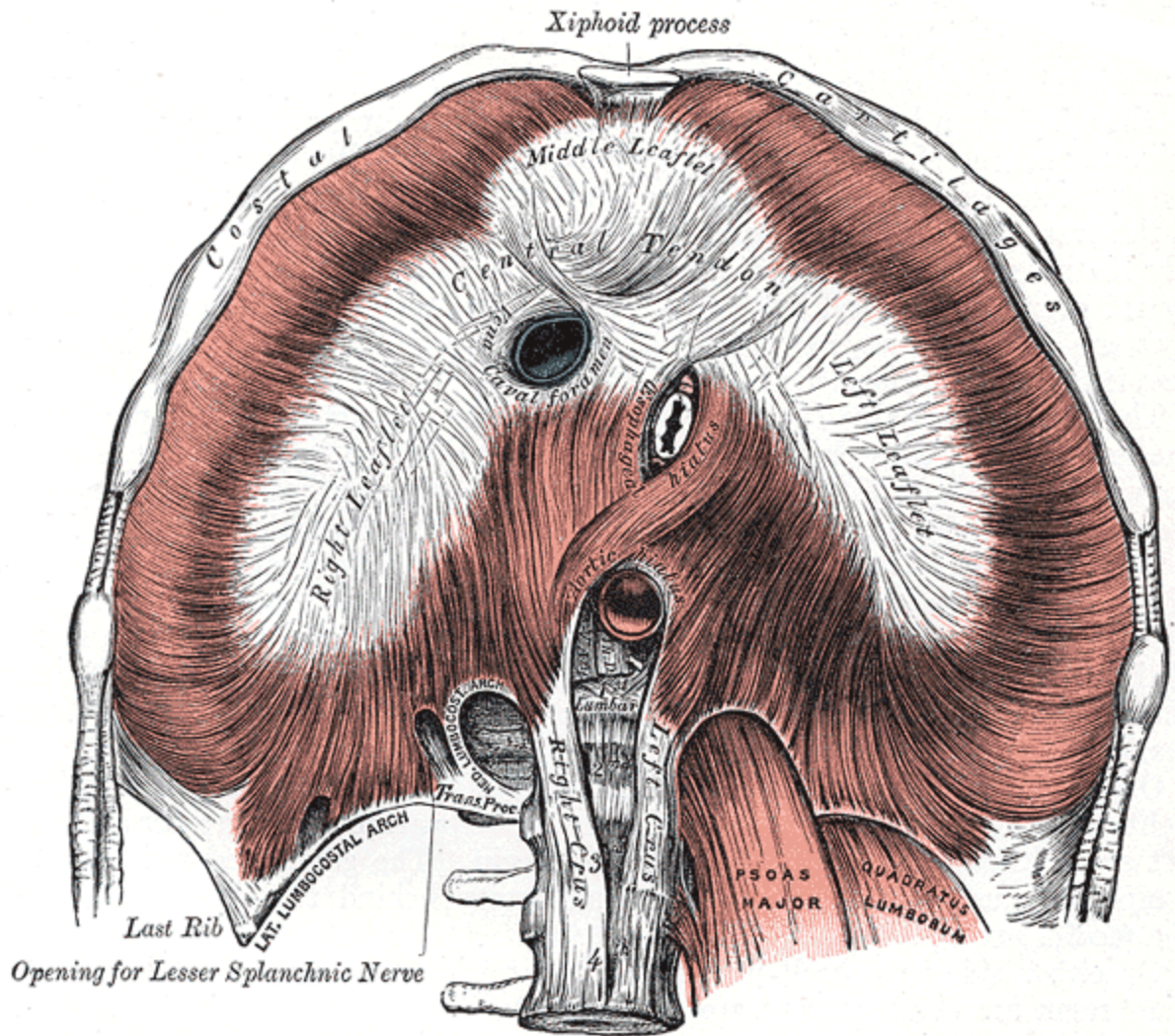








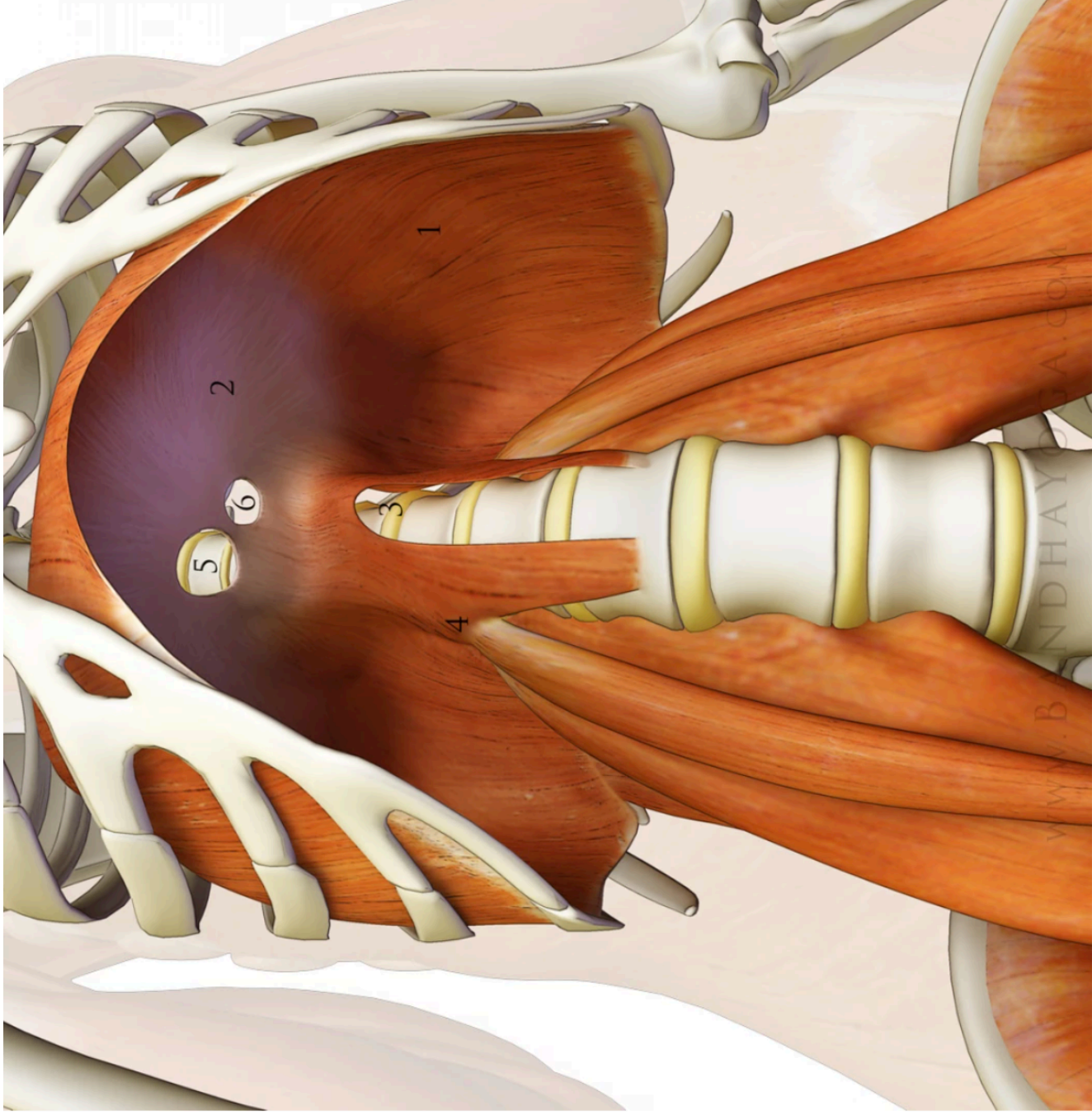


Figure 3: The diaphragm-psoas connection.1) diaphragm 2) diaphragm tendon 3) aortic aperture 4) psoas arcade 5) vena caval aperture 6) esophageal aperture

